REVIEW

Open Access



Choriocapillaris changes in dry age-related macular degeneration and geographic atrophy: a review

Malvika Arya[†], Almyr S. Sabrosa^{1,2†}, Jay S. Duker¹ and Nadia K. Waheed^{1*}

Abstract

Age-related macular degeneration (AMD) is a leading cause of central vision loss worldwide. The progression of dry AMD from early to intermediate stages is primarily characterized by increasing drusen formation and adverse impact on outer retinal cells. Late stage AMD consists of either geographic atrophy (GA), the non-exudative (dry) AMD subtype, or choroidal neovascularization, the exudative (wet) AMD subtype. GA is characterized by outer retinal and choroidal atrophy, specifically the photoreceptor layer, RPE, and choriocapillaris. Much remains to be discovered regarding the pathogenesis of AMD progression and subsequent development of GA. As the functionality of all three layers is closely linked, the temporal sequence of events that end up in atrophy is important in the understanding of the pathogenic pathway of the disease. The advent of OCTA, and particularly of swept-source technology, has allowed for depth-resolved imaging of retinal vasculature and the choriocapillaris. With the use of OCTA, recent studies demonstrate that choriocapillaris flow alterations are closely associated with the development and progression of AMD. Such changes may even possibly offer predictive value in determining progression of GA. This article reviews studies demonstrating choriocapillaris changes in dry AMD and summarizes the existing literature on the potential role of the choriocapillaris as a key factor in the pathogenesis of AMD.

Keywords: Dry age-related macular degeneration, Geographic atrophy, Choriocapillaris, Optical coherence tomography, Optical coherence tomography angiography

Background

The prevalence of age-related macular degeneration (AMD), currently at 6.5% [1] in the US population aged 40 years and above, continues to expand, and is projected to globally affect 196 million people by 2020 [2]. In the US, AMD accounts for more than 54% of visual loss amongst the Caucasian population[3]. The wide-spread nature of dry AMD [4, 5] and the unpredictability of its progression to choroidal neovascularization (CNV), geographic atrophy (GA), or both with sight threatening implications, continues to draw the interest of many investigators to better understand its pathogenesis. The association of dry AMD with the late AMD stages of CNV and GA has intrigued various researchers, and a possible underlying "unified" vascular abnormality

[†]Malvika Arya and Almyr S. Sabrosa contributed equally to this work. ¹New England Eye Center, Tufts Medical Center, Boston, MA, USA Full list of author information is available at the end of the article



has been suggested in its pathogenesis [6-9]. Advances in multimodal imaging have enhanced our understanding of dry AMD, including the identification of high risk features for its progression to GA and CNV, by facilitating high quality in vivo imaging. OCT angiography (OCTA), as a non-invasive, depth-resolved imaging modality has allowed us to explore the role of choroidal vasculature in the pathogenesis of AMD [10-12].

Classification of dry AMD and geographic atrophy

The classification of AMD provides a framework to assess severity in a clinical setting and to gauge the efficacy of therapy. Various AMD grading systems are based on color fundus photography and applied in a clinical setting. Seddon et al. used the Clinical Age-Related Maculopathy Staging system [13] to categorize AMD into the following stages: grade 1 as no AMD (no drusen or a few drusen < 63 μ m), grade 2 as early AMD (intermediate-size drusen 63–124 μ m), grade 3 as intermediate

© The Author(s). 2018 **Open Access** This article is distributed under the terms of the Creative Commons Attribution 4.0 International License (http://creativecommons.org/licenses/by/4.0/), which permits unrestricted use, distribution, and reproduction in any medium, provided you give appropriate credit to the original author(s) and the source, provide a link to the Creative Commons license, and indicate if changes were made. The Creative Commons Public Domain Dedication waiver (http://creativecommons.org/publicdomain/zero/1.0/) applies to the data made available in this article, unless otherwise stated.

^{*} Correspondence: nadiakwaheed@gmail.com

AMD (large drusen \geq 125 µm), grade 4 as geographic atrophy with or without foveal involvement, and grade 5 with neovascularization. However, color fundus photographs are limited in their identification of certain features of dry AMD, such as subretinal drusenoid deposits (SDD) and morphological alterations in RPE adjacent to GA, thereby generating inaccuracies in their classification of AMD. The wide spectrum of phenotypic variations of GA [14] facilitated the development of an OCT-based classification system of GA. OCT imaging of GA closely resembles its histopathological characteristics, as described by Sarks et al. on electron microscopic studies [15], and may be helpful in early recognition, allowing for the modification of high risk characteristics in early stages of the disease. On OCT, classical GA is characterized by atrophy of the outer nuclear layer, external limiting membrane (ELM), ellipsoid zone (EZ), photoreceptors, retinal pigment epithelium (RPE), and choriocapillaris (CC), in the setting of characteristic extracellular deposits, causing increased transmission of the OCT signal below Bruch's membrane [16]. A consensus terminology has been proposed for staging retinal atrophy as complete RPE and outer retinal atrophy (cRORA), incomplete RPE and outer retinal atrophy (iRORA), complete outer retinal atrophy, and incomplete outer retinal atrophy, based on OCT findings [17]. The term nascent GA refers to iRORA, as diminishment of the outer plexiform layer (OPL) and inner nuclear layer (INL) and a break in the ELM, with or without the presence of a hyper-reflective band within the OPL during OCT imaging [16]. Nascent GA was identified as a form of intermediate AMD with high-risk characteristics for progression to GA (cRORA) [16].

The role of the choriocapillaris in the pathogenesis of AMD remains controversial. We performed a review of histopathological and OCT/OCTA imaging studies to explore the role of the choriocapillaris (CC) in the pathogenesis of dry AMD. A literature search was performed on PubMed using various forms of the following keywords: choriocapillaris, dry AMD, geographic atrophy, OCT, OCTA. We also reviewed pertinent articles from the bibliography of citations retrieved during this literature search.

Review

Histopathological findings of dry AMD

The RPE acts as a blood-retina barrier and has multiple functions, including the nourishment of photoreceptors, phagocytosis of photoreceptor debris, and wound healing in a symbiotic relationship with its underlying Bruch's membrane and CC. Choroidal vasculature lacks autoregulation and its hypoperfusion impairs functionality of the RPE and photoreceptor layer. A genetic predisposition, aging, oxidative damage, and inflammation can also disrupt this mutualistic relationship between the RPE, Bruch's membrane, and CC, participating in the development of drusen and pigmentary abnormalities at the level of the RPE [18].

Various histopathologic studies have implicated CC loss as an initiating factor for the development of AMD, while other investigators have observed a secondary attenuation of the CC triggered by RPE abnormalities. Histopathologic studies have demonstrated that the loss of the CC precedes RPE degeneration [19, 20]. Biesemeier et al. used light and electron microscopy to demonstrate a thickened Bruch's membrane with increased basal laminar deposits between the RPE and its basement membrane, and basal linear deposits within Bruch's membrane itself. This was accompanied by an increased loss of photoreceptors, RPE cells, and CC in eyes with AMD. They concluded that CC loss is an aging phenomenon that precedes RPE atrophy and the loss of photoreceptors in AMD [19]. Lengyel et al. demonstrated a spatial relationship between equatorial drusen and intercapillary pillars of the CC, suggestive as an initial site of drusen deposition [21]. Increased sub-RPE deposit density has also been correlated with CC loss and the development of drusen over areas of the choroid with ghost vessels [22]. Pilgrim et al. demonstrated, using a primary cell culture model, that sub-RPE deposits in AMD are produced by the RPE and regulated by a combination of the RPE, loss of permeability of Bruch's membrane and the CC complex [23]. Seddon et al. studied histopathological changes in the CC in AMD in a small number of eyes, but found that CC loss occurs without RPE atrophy in the early and intermediate stages of AMD [24]. Furthermore, a severe attenuation of the CC was also evident in the submacular area in the later stages of both exudative and non-exudative AMD [24].

Conversely, Seddon et al. also reported RPE atrophy with a preserved choriocapillaris at the edges of GA [24]. A loss of RPE preceding CC atrophy in GA has been well documented [25]. Bhutto and Lutty, following a comprehensive literature review, postulated that in exudative AMD, disruption of the photoreceptor/RPE/ Bruch's membrane/choroidal vascular complex results from an initial insult to choroidal vasculature, whereas RPE dysfunction as a primary insult is predictive of atrophic AMD [18]. They also demonstrated, histopathologically, that preservation of the CC at the edge of RPE atrophy precedes CC attenuation in GA [26]. In areas of total RPE atrophy in GA eyes, McLeod et al. demonstrated a reduction in the mean vascular area of the CC and compromise in its function, without obliteration of the CC [27]. They suggested that RPE degeneration is the primary abnormality due to cellular stress and genetic factors in eyes with GA with secondary

choriocapillaris sclerosis [27]. Sarks et al. traced the evolution of GA with clinicopathological studies using electron microscopy [15]. They demonstrated progressive failure of the cellular metabolism of RPE cells with accumulation of basal laminar deposits and shedding of membranous debris. The RPE was attenuated with cellular dysmorphia and layering of abnormal cells in the junctional zone. Age-related patchy thickening and hyalinization of Bruch's membrane extending to the intercapillary pillars expanded corresponding to the area of incipient atrophy and appeared to result from RPE degeneration [15]. Advanced RPE phenotypic variations and the aggregation of morphologically altered RPE cells adjacent to GA has been demonstrated by other investigators as well [28, 29]. Furthermore, Kochounian et al. found a variant of a retinal G protein-coupled receptor (RGR-d) synthesized by the RPE that is predominantly located at the intercapillary pillars of the CC and precedes the formation of drusen at that location [30]. Bird et al. found loss of photoreceptor cells beyond the edge of GA by light, electronic, and autofluorescence microscopy, in the absence of demonstrable morphological changes of the RPE and Bruch's membrane [31]. Overall, it remains challenging to differentiate the cause-and-consequence relationship between the surrogate markers of AMD, including drusen deposition and RPE pigmentary changes, and CC loss by histopathological studies. Histopathological assessment lacks the advantage of in vivo cross-sectional imaging of the chorioretinal layers by OCT/OCTA, and longitudinal follow-up of patients to better understand the cause-and-consequence relationship of different tissue changes.

Studies have suggested that the alternative complement pathway and membrane attack complex (MAC) in the choroid also play key roles in the pathogenesis of AMD and GA [32]. Mullins et al. postulated that the deposition of complement pathway complexes acts as an activating event for the loss of the CC in early AMD and for drusen formation [22]. This group also found that eyes with a high risk genotype accompanied by complement gene polymorphism have elevated levels of MAC with an increased risk of CC loss, as compared to eyes with a low risk genotype [33]. The deposition of MAC was observed in the outer aspect of Bruch's membrane and extracellular matrix of the CC prior to CC loss in early AMD and GA [33]. Chirco et al. also observed the preferential deposition of MAC in the basement membrane of the CC endothelium [34], and choroidal endothelial cells were found to be susceptible to complement-mediated cytolysis following exposure to MAC [35]. Whitmore et al. also described CC loss in the early stages of AMD caused by complement activation [36]. Evidently, molecular mechanisms involved in the pathogenesis of AMD cause inflammation and cellular injury at the level of the CC, resulting in its atrophy.

Studies have shown an increased risk of sub-RPE deposits in dry AMD [37] and of CNV development with smoking [38, 39]. Oxidative radicals, such as hydroquinone, accumulate in Bruch's membrane and oxidative injury may trigger apoptosis of RPE cells over a period of time [27]. The association of exudative AMD with hypertension [38, 40-42] and incident myocardial infarction [43] is well-documented. However, the specific relationship between hypertension and dry AMD has not yet been identified [40]. The pathogenesis of atherosclerosis is multifactorial and partially guided by inflammatory factors, such as C-reactive protein, lipoprotein(a), fibrinogen, interlukin-6, and complements 3 and 4 [18]. Bhutto and Lutty have demonstrated an increased concentration of lipoprotein(a) in the choroidal arteries of eyes with early wet AMD, suggestive of local inflammatory insult and a possible role of atherosclerosis in the pathogenesis of CNV [18]. Van Leeuwen et al. demonstrated that hypertension and atherosclerosis are independent risk factors for AMD [44].

OCT/OCTA imaging of dry AMD

In vivo imaging by OCT has significantly enhanced our understanding of chorioretinal disorders, including AMD, with respect to their early recognition, pathogenesis, disease progression, and treatment paradigms. OCT is a non-invasive imaging technique that can generate cross-sectional images at a given retinal location within seconds. OCTA is a functional extension of OCT, and couples angiographic information with the structural information of OCT. Two widely used OCTA types are spectral-domain OCTA (SD-OCTA) and swept-source OCTA (SS-OCTA), which differ primarily in their light source. SD-OCTA consists of a broad-bandwidth light source coupled with a spectrometer, while SS-OCTA uses an array of photodetectors and a tunable laser light source that sweeps through a range of frequencies. Since SS-OCTA systems are not limited by camera reading rates, SS-OCTA can achieve faster acquisition speeds, at 100,000-400,000 A-scans per second. Comparatively, SD-OCTA imaging speeds are ~ 70,000 A-scans per second. Faster scan times allow for a greater retinal field of view and higher resolution due to increased sampling density. Additionally, the light source of SS-OCTA operates at a wavelength of ~1050 nm, compared to the 840 nm of SD-OCTA, allowing for increased signal depth-penetration through the RPE, pigmentary clumps, and drusen. This aspect of SS-OCTA is particularly useful in the imaging of the choriocapillaris [45]. Compared to structural OCT, OCTA imaging of the CC has allowed for its better visualization and differentiation [46].

Currently, OCTA imaging is limited in its detection of blood flow in individual choriocapillary vessels. However, areas of absent flow signal (flow voids) are detectable in the CC [47]. Spaide examined these flow voids by OCTA and detected CC flow alterations in the fellow eyes of patients with late AMD [47]. Similarly, increased CC void size has been observed in patients with intermediate dry AMD with exudative AMD in the fellow eye, as compared to eyes with intermediate dry AMD without neovascular AMD in the fellow eye [48]. Additionally, SS-OCTA was used to observe a reduction of CC density and focal areas of CC flow impairment in eves with early dry AMD, as compared to age-matched normal eyes [49]. Figure 1 demonstrates visualization of CC loss using SS-OCTA. A direct correlation between decreasing CC vascular density and increasing density of sub-RPE deposits has also been observed. Subretinal drusenoid deposits (SDD), preferentially located in the rod-rich perifoveal area, and basal linear deposits (BlinD) in the cone-dominant fovea are increasingly prevalent in dry AMD [50]. Reticular pseudodrusen (RPD) are also considered SDD by some investigators as precursors of AMD progression [51]. Reduced CC flow and CC vessel density have been observed with RPD [52]. In fact, RPD are associated with greater CC loss as compared to eyes with other drusen [53]. Furthermore, it has been shown that, in a third of patients with RPD, this CC flow impairment extends beyond the margins of the area of RPD itself [54]. All these findings suggest that the accumulation of SDD (RPD) could be a surrogate marker for outer retinal hypoxia. Overall, CC flow alterations appear to play a dominant role in the pathogenesis of dry AMD.

OCTA devices are limited in their sensitivity thresholds for the slowest detectable and fastest distinguishable blood flow speeds. Since the decorrelation signal that identifies blood flow is dependent on the interscan time between two consecutive B-scans at a particular location, prolongation of this interscan time would increase the threshold for slowest detectable flow, thereby allowing for distinction between CC atrophy and CC flow attenuation. Variable interscan time analysis (VISTA) alters this interscan time by comparing not only consecutive B-scans, but alternate B-scans as well [55]. Moult et al. used VISTA to observe a slowing of CC flow underneath lesions of nascent GA and CC loss under drusen associated GA [56]. In these areas of CC atrophy, underlying larger choroidal vessels may be displaced upwards and visualized on en face OCTA at the level of the CC [49]. Figure 2 depicts a GA lesion with CC loss and inward displacement of larger choroidal vessels.

CC alterations have also been visualized extending beyond the borders of GA [55]. However, it was noted that CC alterations within the GA lesion itself were primarily atrophic, with substantial flow impairment as well, while those extending beyond the lesion were primarily diminished flow. Asymmetric CC flow impairment of varying degrees was seen beyond the margins of GA [49]. Kavnata et al. also showed CC flow impairment beyond the area of GA, with RPE preservation [57]. Similarly, Sacconi et al. also reported decreased CC vessel density at the margins of GA [58], and Cicinelli et al. found CC diminution, instead of CC loss, in areas bordering GA

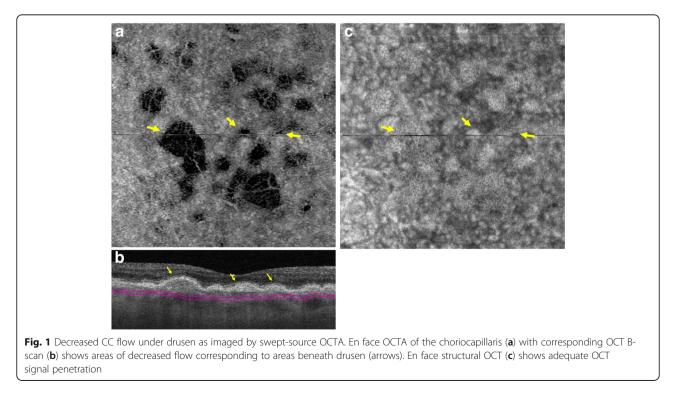



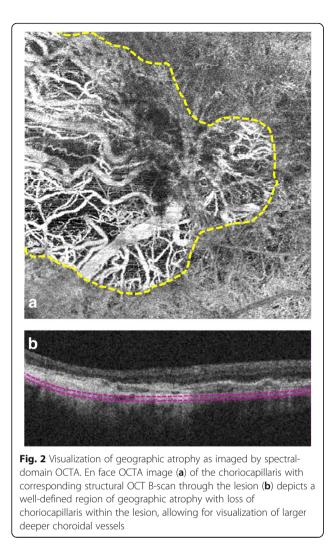

[59]. Consequently, it has been hypothesized that CC flow impairment at the margins of GA may predict direction and rate of growth of GA [60]. Overall, the aforementioned studies suggest that CC flow alterations may precede overlying RPE atrophy. Perhaps such CC alterations may eventually be able to predict areas of GA progression.

On the contrary, Seddon et al. used OCT to demonstrate that the progression of AMD to NV and GA followed abnormalities at the level of the photoreceptor layer, and particularly the EZ [61]. Pelligrini et al. compared CC impairment in GA to that in Stargardt's disease [62], characterized by a loss of photoreceptors. Patients with Stargardt's disease showed an extensive loss of CC with preserved RPE at the margins, whereas GA was primarily associated with RPE loss, leading to photoreceptor loss, and decreased CC circulation at the margins of GA [62]. Thus, these studies suggest that perhaps, the CC, while playing a key role in GA progression, may in fact not be the instigating event itself.

Limitations of OCT/OCTA

OCT and OCTA have been instrumental in furthering our understanding of the various stages of dry AMD. However, OCTA does come with certain limitations, especially during investigation of the CC. OCTA images may be affected by segmentation errors and various artifacts. Dry AMD causes alterations in the structure of the RPE, such as elevation with drusen, or hyper-transmission of signal with GA. These changes in contour can alter automated segmentation algorithms, thereby affecting qualitative analysis of OCTA en face images or quantitative analysis, such as measurement of the thickness of various choroidal layers. OCTA images can also be affected by projection artifacts, in which overlying vessels appear in deeper retinal layers. These artifacts may particularly affect analysis of the outer retinal and choroidal layers, where flow may be falsely perceived, i.e. in flow void areas. Assessment of the CC may also be limited by shadow artifact. Due to the hyper-reflective nature of the RPE or drusen, signal loss below the RPE or drusenoid deposits may occur, limiting visualization of the CC. These areas of decreased OCTA signal may falsely appear as areas of nonperfusion.

Signal attenuation and segmentation errors in CC slabs in the presence of soft drusen have been well documented as causing false interpretation of CC flow impairment [63]. Lane et al. demonstrated that SS-OCTA, with a longer wavelength of 1050 nm compared to SD-OCTA, was less prone to shadowing artifact in the presence of drusen [45]. Compared to SD-OCTA, SS-OCTA offers increased depth-penetration because of its longer wavelength, and thus, more reliable CC imaging [49]. Despite its limitations, compared to other imaging methods, Corbelli et al. found OCTA to be a reliable modality for the qualitative and quantitative analysis of GA, as well as pathological foveal involvement, and the detection of occult CNV in the presence of dry AMD [64]. They also found manual segmentation to be necessary to overcome segmentation errors, allowing for improved visualization of CC alterations.

Alten et al. demonstrated reliable automated segmentation of early and intermediate AMD by OCTA [63]. However, the reliability of automatic segmentation in the presence of large drusen and GA remains questionable [65]. Moult et al. showed that choosing a slab slightly posterior to the anatomically correct location of the CC may provide more reliable imaging of the CC, due to a persistence of the decorrelation signal posteriorly [66]. Additionally, as described above, the VISTA algorithm has been used to distinguish between CC flow impairment and CC atropthy [56]. To further overcome the limitations of OCTA artifacts, Campbell et al. have described a projection artifact removal algorithm that neutralizes projection artifacts while preserving flow signal [67]. Improved visualization of the CC has also been achieved by multiple en face averaging of OCTA, leading to improved demarcation of capillary walls with a better delineation of intervascular spaces [68]. This technique has the potential to improve quantification methods of the CC. Further advances in OCTA imaging techniques will improve visualization and assessment of the CC. Currently, despite its limitations, OCTA has provided much valuable insight into CC alterations associated with dry AMD.

Conclusions

It remains unclear whether hypoxia induced by CC flow impairment plays a predominant role in a mutually exclusive way or has a symbiotic link in the pathogenesis of AMD. Indeed, studies have suggested that molecular mechanisms within the RPE and photoreceptors associated with aging and stimulated by genetic or environmental factors also play a role. While much remains to be determined regarding the role of the CC in dry AMD, OCTA holds great promise in furthering our understanding of the pathophysiology of dry AMD, monitoring its progression, and assessing treatment.

Funding

This work was supported in part by a grant from the Macula Vision Research Foundation.

Authors' contributions

All authors contributed directly to the planning, executions of the work reported. All authors read and approved the final manuscript.

Competing interests

Jay S. Duker is a consultant for and receives research support from Carl Zeiss Meditec and Optovue. Nadia K. Waheed is a consultant for Optovue, and receives research support from Carl Zeiss Meditec, Topcon Medical Systems, and Nidek Medical Products.

Author details

¹New England Eye Center, Tufts Medical Center, Boston, MA, USA. ²Institude of Ophthalmology, Rio de Janeiro, Brazil.

Received: 8 March 2018 Accepted: 29 August 2018 Published online: 15 September 2018

References

- Klein R, Chou CF, Klein BE, Zhang X, Meuer SM, Saaddine JB. Prevalence of age-related macular degeneration in the US population. Arch Ophthalmol. 2011;129:75–80.
- Klein R, Klein BE, Linton KL. Prevalence of age-related maculopathy. The Beaver Dam Eye Study. Ophthalmology. 1992;99:933–43.
- Congdon N, O'Colmain B, Klaver CC, Klein R, Muñoz B, Friedman DS, et al. Causes and prevalence of visual impairment among adults in the United States. Arch Ophthalmol. 2004;122:477–85.
- Velez-Montoya R, Oliver SC, Olson JL, Fine SL, Quiroz-Mercado H, Mandava N. Current knowledge and trends in age-related macular degeneration: genetics, epidemiology, and prevention. Retina. 2014;34:423–41.
- Friedman DS, O'Colmain BJ, Muñoz B, Tomany SC, McCarty C, de Jong PT, et al. Prevalence of age-related macular degeneration in the United States. Arch Ophthalmol. 2004;122:564–72.
- Bhisitkul RB, Mendes TS, Rofagha S, Enanoria W, Boyer DS, Sadda SR, et al. Macular atrophy progression and 7-year vision outcomes in subjects from the ANCHOR, MARINA, and HORIZON studies: the SEVEN-UP study. Am J Ophthalmol. 2015;159:915–24.e2.

- Daniel E, Shaffer J, Ying GS, Grunwald JE, Martin DF, Jaffe GJ, et al. Outcomes in eyes with retinal angiomatous proliferation in the comparison of age-related macular degeneration treatments trials (CATT). Ophthalmology. 2016;123:609–16.
- Kaszubski P, Ben Ami T, Saade C, Smith RT. Geographic atrophy and choroidal neovascularization in the same eye: a review. Ophthalmic Res. 2016;55:185–93.
- Saade C, Ganti B, Marmor M, Freund KB, Smith RT. Risk characteristics of the combined geographic atrophy and choroidal neovascularisation phenotype in age-related macular degeneration. Br J Ophthalmol. 2014;98:1729–32.
- 10. de Carlo TE, Romano A, Waheed NK, Duker JS. A review of optical coherence tomography angiography (OCTA). Int J Retina Vitreous. 2015;1:5.
- Matsunaga D, Yi J, Puliafito CA, Kashani AH. OCT angiography in healthy human subjects. Ophthalmic Surg Lasers Imaging Retina. 2014;45:510–5.
- Jia Y, Bailey ST, Hwang TS, McClintic SM, Gao SS, Pennesi ME, et al. Quantitative optical coherence tomography angiography of vascular abnormalities in the living human eye. Proc Natl Acad Sci U S A. 2015;112:E2395–402.
- Seddon JM, Sharma S, Adelman RA. Evaluation of the clinical age-related maculopathy staging system. Ophthalmology. 2006;113:260–6.
- Fleckenstein M, Charbel Issa P, Helb HM, Schmitz-Valckenberg S, Finger RP, Scholl HP, et al. High-resolution spectral domain-OCT imaging in geographic atrophy associated with age-related macular degeneration. Invest Ophthalmol Vis Sci. 2008;49:4137–44.
- Sarks JP, Sarks SH, Killingsworth MC. Evolution of geographic atrophy of the retinal pigment epithelium. Eye (Lond). 1988;2(Pt 5):552–77.
- Wu Z, Luu CD, Ayton LN, Goh JK, Lucci LM, Hubbard WC, et al. Optical coherence tomography-defined changes preceding the development of drusen-associated atrophy in age-related macular degeneration. Ophthalmology. 2014;121:2415–22.
- Sadda SR, Guymer R, Holz FG, Schmitz-Valckenberg S, Curcio CA, Bird AC, et al. Consensus definition for atrophy associated with age-related macular degeneration on OCT: classification of atrophy report 3. Ophthalmology. 2018;125:537–48.
- Bhutto I, Lutty G. Understanding age-related macular degeneration (AMD): relationships between the photoreceptor/retinal pigment epithelium/ Bruch's membrane/choriocapillaris complex. Mol Asp Med. 2012;33:295–317.
- Biesemeier A, Taubitz T, Julien S, Yoeruek E, Schraermeyer U. Choriocapillaris breakdown precedes retinal degeneration in age-related macular degeneration. Neurobiol Aging. 2014;35:2562–73.
- Curcio CA, Saunders PL, Younger PW, Malek G. Peripapillary chorioretinal atrophy: Bruch's membrane changes and photoreceptor loss. Ophthalmology. 2000;107:334–43.
- 21. Lengyel I, Tufail A, Hosaini HA, Luthert P, Bird AC, Jeffery G. Association of drusen deposition with choroidal intercapillary pillars in the aging human eye. Invest Ophthalmol Vis Sci. 2004;45:2886–92.
- Mullins RF, Johnson MN, Faidley EA, Skeie JM, Huang J. Choriocapillaris vascular dropout related to density of drusen in human eyes with early agerelated macular degeneration. Invest Ophthalmol Vis Sci. 2011;52:1606–12.
- Pilgrim MG, Lengyel I, Lanzirotti A, Newville M, Fearn S, Emri E, et al. Subretinal pigment epithelial deposition of drusen components including hydroxyapatite in a primary cell culture model. Invest Ophthalmol Vis Sci. 2017;58:708–19.
- Seddon JM, McLeod DS, Bhutto IA, Villalonga MB, Silver RE, Wenick AS, et al. Histopathological insights into choroidal vascular loss in clinically documented cases of age-related macular degeneration. JAMA Ophthalmol. 2016;134:1272–80.
- Korte GE, Reppucci V, Henkind P. RPE destruction causes choriocapillary atrophy. Invest Ophthalmol Vis Sci. 1984;25:1135–45.
- Lutty G, Grunwald J, Majji AB, Uyama M, Yoneya S. Changes in choriocapillaris and retinal pigment epithelium in age-related macular degeneration. Mol Vis. 1999;5:35.
- 27. McLeod DS, Grebe R, Bhutto I, Merges C, Baba T, Lutty GA. Relationship between RPE and choriocapillaris in age-related macular degeneration. Invest Ophthalmol Vis Sci. 2009;50:4982–91.
- Zanzottera EC, Ach T, Huisingh C, Messinger JD, Spaide RF, Curcio CA. Visualizing retinal pigment epithelium phenotypes in the transition to geographic atrophy in age-related macular degeneration. Retina. 2016; 36(Suppl 1):S12–25.
- Rudolf M, Vogt SD, Curcio CA, Huisingh C, McGwin G Jr, Wagner A, et al. Histologic basis of variations in retinal pigment epithelium autofluorescence in eyes with geographic atrophy. Ophthalmology. 2013;120:821–8.

- Kochounian H, Johnson LV, Fong HK. Accumulation of extracellular RGR-d in Bruch's membrane and close association with drusen at intercapillary regions. Exp Eve Res. 2009;88:1129–36.
- 31. Bird AC, Phillips RL, Hageman GS. Geographic atrophy: a histopathological assessment. JAMA Ophthalmol. 2014;132:338–45.
- Edwards AO, Ritter R 3rd, Abel KJ, Manning A, Panhuysen C, Farrer LA. Complement factor H polymorphism and age-related macular degeneration. Science. 2005;308:421–4.
- Mullins RF, Dewald AD, Streb LM, Wang K, Kuehn MH, Stone EM. Elevated membrane attack complex in human choroid with high risk complement factor H genotypes. Exp Eye Res. 2011;93:565–7.
- 34. Chirco KR, Tucker BA, Stone EM, Mullins RF. Selective accumulation of the complement membrane attack complex in aging choriocapillaris. Exp Eye Res. 2016;146:393–7.
- Zeng S, Whitmore SS, Sohn EH, Riker MJ, Wiley LA, Scheetz TE, et al. Molecular response of chorioretinal endothelial cells to complement injury: implications for macular degeneration. J Pathol. 2016;238:446–56.
- Whitmore SS, Sohn EH, Chirco KR, Drack AV, Stone EM, Tucker BA, et al. Complement activation and choriocapillaris loss in early AMD: implications for pathophysiology and therapy. Prog Retin Eye Res. 2015;45:1–29.
- Espinosa-Heidmann DG, Suner IJ, Catanuto P, Hernandez EP, Marin-Castano ME, Cousins SW. Cigarette smoke-related oxidants and the development of sub-RPE deposits in an experimental animal model of dry AMD. Invest Ophthalmol Vis Sci. 2006;47:729–37.
- Hogg RE, Woodside JV, Gilchrist SE, Graydon R, Fletcher AE, Chan W, et al. Cardiovascular disease and hypertension are strong risk factors for choroidal neovascularization. Ophthalmology. 2008;115:1046–52.e2.
- Tomany SC, Wang JJ, Van Leeuwen R, Klein R, Mitchell P, Vingerling JR, et al. Risk factors for incident age-related macular degeneration: pooled findings from 3 continents. Ophthalmology. 2004;111:1280–7.
- Hyman L, Schachat AP, He Q, Leske MC. Hypertension, cardiovascular disease, and age-related macular degeneration. Age-Related Macular Degeneration Risk Factors Study Group. Arch Ophthalmol. 2000;118:351–8.
- 41. Risk factors for neovascular age-related macular degeneration. The Eye Disease Case-Control Study Group. Arch Ophthalmol.1992;110:1701–8.
- Age-Related Eye Disease Study Research Group. Risk factors associated with age-related macular degeneration. A case-control study in the age-related eye disease study: Age-Related Eye Disease Study Report Number 3. Ophthalmology. 2000;107:2224–32.
- Duan Y, Mo J, Klein R, Scott IU, Lin HM, Caulfield J, et al. Age-related macular degeneration is associated with incident myocardial infarction among elderly Americans. Ophthalmology. 2007;114:732–7.
- van Leeuwen R, Ikram MK, Vingerling JR, Witteman JC, Hofman A, de Jong PT. Blood pressure, atherosclerosis, and the incidence of age-related maculopathy: the Rotterdam study. Invest Ophthalmol Vis Sci. 2003;44:3771–7.
- Lane M, Moult EM, Novais EA, Louzada RN, Cole ED, Lee B, et al. Visualizing the choriocapillaris under drusen: comparing 1050-nm swept-source versus 840-nm spectral-domain optical coherence tomography angiography. Invest Ophthalmol Vis Sci. 2016;57:OCT585–90.
- Ferrara D, Waheed NK, Duker JS. Investigating the choriocapillaris and choroidal vasculature with new optical coherence tomography technologies. Prog Retin Eye Res. 2016;52:130–55.
- Spaide RF. Choriocapillaris flow features follow a power law distribution: implications for characterization and mechanisms of disease progression. Am J Ophthalmol. 2016;170:58–67.
- Borrelli E, Uji A, Sarraf D, Sadda SR. Alterations in the choriocapillaris in intermediate age-related macular degeneration. Invest Ophthalmol Vis Sci. 2017;58:4792–8.
- Waheed NK, Moult EM, Fujimoto JG, Rosenfeld PJ. Optical coherence tomography angiography of dry age-related macular degeneration. Dev Ophthalmol. 2016;56:91–100.
- Curcio CA, Messinger JD, Sloan KR, McGwin G, Medeiros NE, Spaide RF. Subretinal drusenoid deposits in non-neovascular age-related macular degeneration: morphology, prevalence, topography, and biogenesis model. Retina. 2013;33:265–76.
- Schmitz-Valckenberg S, Alten F, Steinberg JS, Jaffe GJ, Fleckenstein M, Mukesh BN, et al. Reticular drusen associated with geographic atrophy in age-related macular degeneration. Invest Ophthalmol Vis Sci. 2011;52:5009–15.
- Alten F, Heiduschka P, Clemens CR, Eter N. Exploring choriocapillaris under reticular pseudodrusen using OCT-Angiography. Graefes Arch Clin Exp Ophthalmol. 2016;254:2165–73.

- Nesper PL, Soetikno BT, Fawzi AA. Choriocapillaris nonperfusion is associated with poor visual acuity in eyes with reticular pseudodrusen. Am J Ophthalmol. 2017;174:42–55.
- Chatziralli I, Theodossiadis G, Panagiotidis D, Pousoulidi P, Theodossiadis P. Choriocapillaris' alterations in the presence of reticular pseudodrusen compared to drusen: study based on OCTA findings. Int Ophthalmol. 2017. https://doi.org/10.1007/s10792-017-0671-7.
- Choi W, Moult EM, Waheed NK, Adhi M, Lee B, Lu CD, et al. Ultrahigh-speed, swept-source optical coherence tomography angiography in nonexudative age-related macular degeneration with geographic atrophy. Ophthalmology. 2015;122:2532–44.
- Moult EM, Waheed NK, Novais EA, Choi W, Lee B, Ploner SB, et al. Sweptsource optical coherence tomography angiography reveals choriocapillaris alterations in eyes with nascent geographic atrophy and drusen-associated geographic atrophy. Retina. 2016;36(Suppl 1):S2–S11.
- Kvanta A, Casselholm de Salles M, Amrén U, Bartuma H. Optical coherence tomography angiography of the foveal microvasculature in geographic atrophy. Retina. 2017;37:936–42.
- Sacconi R, Corbelli E, Carnevali A, Querques L, Bandello F, Querques G. Optical coherence tomography angiography in geographic atrophy. Retina. 2017. https://doi.org/10.1097/IAE.000000000001873.
- Cicinelli MV, Rabiolo A, Sacconi R, Carnevali A, Querques L, Bandello F, et al. Optical coherence tomography angiography in dry age-related macular degeneration. Surv Ophthalmol. 2018;63(2):236–44.
- Lindner M, Böker A, Mauschitz MM, Göbel AP, Fimmers R, Brinkmann CK, et al. Directional kinetics of geographic atrophy progression in age-related macular degeneration with foveal sparing. Ophthalmology. 2015;122:1356– 65.
- Ferrara D, Silver RE, Louzada RN, Novais EA, Collins GK, Seddon JM. Optical coherence tomography features preceding the onset of advanced agerelated macular degeneration. Invest Ophthalmol Vis Sci. 2017;58:3519–29.
- Pellegrini M, Acquistapace A, Oldani M, Cereda MG, Giani A, Cozzi M, et al. Dark atrophy: an optical coherence tomography angiography study. Ophthalmology. 2016;123:1879–86.
- Alten F, Lauermann JL, Clemens CR, Heiduschka P, Eter N. Signal reduction in choriocapillaris and segmentation errors in spectral domain OCT angiography caused by soft drusen. Graefes Arch Clin Exp Ophthalmol. 2017;255:2347–55.
- Corbelli E, Sacconi R, Rabiolo A, Mercuri S, Carnevali A, Querques L, et al. Optical coherence tomography angiography in the evaluation of geographic atrophy area extension. Invest Ophthalmol Vis Sci. 2017;58: 5201–8.
- Lauermann JL, Eter N, Alten F. Optical coherence tomography angiography offers new insights into choriocapillaris perfusion. Ophthalmologica. 2018; 239:74–84.
- Moult E, Choi W, Waheed NK, Adhi M, Lee B, Lu CD, et al. Ultrahigh-speed swept-source OCT angiography in exudative AMD. Ophthalmic Surg Lasers Imaging Retina. 2014;45:496–505.
- Campbell JP, Zhang M, Hwang TS, Bailey ST, Wilson DJ, Jia Y, et al. Detailed vascular anatomy of the human retina by projection-resolved optical coherence tomography angiography. Sci Rep. 2017;7:42201.
- Uji A, Balasubramanian S, Lei J, Baghdasaryan E, Al-Sheikh M, Sadda SR. Choriocapillaris imaging using multiple en face optical coherence tomography angiography image averaging. JAMA Ophthalmol. 2017;135: 1197–204.

Ready to submit your research? Choose BMC and benefit from:

- fast, convenient online submission
- thorough peer review by experienced researchers in your field
- rapid publication on acceptance
- support for research data, including large and complex data types
- gold Open Access which fosters wider collaboration and increased citations
- maximum visibility for your research: over 100M website views per year

At BMC, research is always in progress.

Learn more biomedcentral.com/submissions

